

Scotland's Rural College

First porcine abortion associated with *Trueperella abortus* in the United Kingdom

Jorgensen, PJ; Ahmed, Marwa; Thomson, JR; Laemmler, Christoph; Bell, Jennifer; Alssahen, Mazen; Abdulmawjood, Amir; Frazer, Eilidh; Foster, G

Published in:
Veterinary Record Case Reports

DOI:
[10.1002/vrc2.129](https://doi.org/10.1002/vrc2.129)

Print publication: 01/12/2021

Document Version
Publisher's PDF, also known as Version of record

[Link to publication](#)

Citation for published version (APA):
Jorgensen, PJ., Ahmed, M., Thomson, JR., Laemmler, C., Bell, J., Alssahen, M., Abdulmawjood, A., Frazer, E., & Foster, G. (2021). First porcine abortion associated with *Trueperella abortus* in the United Kingdom. *Veterinary Record Case Reports*, 9(4), [e129]. <https://doi.org/10.1002/vrc2.129>

General rights

Copyright and moral rights for the publications made accessible in the public portal are retained by the authors and/or other copyright owners and it is a condition of accessing publications that users recognise and abide by the legal requirements associated with these rights.

- Users may download and print one copy of any publication from the public portal for the purpose of private study or research.
- You may not further distribute the material or use it for any profit-making activity or commercial gain
- You may freely distribute the URL identifying the publication in the public portal ?


Take down policy

If you believe that this document breaches copyright please contact us providing details, and we will remove access to the work immediately and investigate your claim.

CASE REPORT

Food/farmed animals

First porcine abortion associated with *Trueperella abortusuis* in the United Kingdom

Pernille Knøs Jørgensen¹  | Marwa F. E. Ahmed² | Jill Thomson³ | Christoph Lämmler⁴ | Jennifer Bell³ | Mazen Alssahen⁴ | Amir Abdulmawjood⁵ | Eilidh Fraser¹ | Geoffrey Foster⁶

¹ Veterinary Services, SRUC, Aberdeen, UK² Hygiene and Zoonoses Department, Faculty of Veterinary Medicine, Mansoura University, Mansoura, Egypt³ Veterinary Services, SRUC, Edinburgh, UK⁴ Institut für Hygiene und Infektionskrankheiten der Tiere, Justus-Liebig-Universität Gießen, Gießen, Germany⁵ Institute of Food Quality and Food Safety, University of Veterinary Medicine Hannover, Hannover, Germany⁶ Veterinary Services, SRUC, Inverness, UK**Correspondence**

Pernille Knøs Jørgensen, Veterinary Services, SRUC, Aberdeen, AB219TB, UK.
Email: pernille.jorgensen@sruc.ac.uk

Abstract

The present study reports the isolation of *Trueperella abortusuis* from pooled foetal stomach contents of aborted swine fetuses from a single sow in North-East Scotland, United Kingdom. The organism was not isolated in purity; however a diagnosis of fetopathy due to *T. abortusuis* was made, due to predominant growth of the bacterium in addition to confirmative histopathological findings. As far as the authors are aware, this is the first report of the isolation of *T. abortusuis* from porcine abortion material in the United Kingdom.

KEYWORDS

abortion, disease investigation, microbiology, pathology, pigs

BACKGROUND

Trueperella abortusuis (formerly known as *Arcanobacterium abortusuis*) was initially described by Azuma et al in 2009,¹ based on isolation of the bacterium from a placenta of a sow following abortion in Japan. Subsequently, the bacterium was isolated from pigs in Germany and the US.^{2–5} Isolation from cats and a dog has also been reported.⁶ We report the isolation of *T. abortusuis* from the stomach contents of aborted swine fetuses in the United Kingdom.

CASE PRESENTATION

A 450-sow breeding herd in North-East Scotland with a weekly batch farrowing system reported four abortions within a 3-week period in April 2019. Replacement gilts were home-bred. Routine vaccination of adult breeding stock against *E. coli*, rotavirus, porcine circovirus type 2 and parvovirus was practised. Service was by AI only, with boars used as teasers. Five pig fetuses were submitted to Scotland's Rural College Veterinary Services Centre at Aberdeen for post-mortem examination and investigation. The dam was a 2-year-old

sow, which aborted all her piglets on day 95 of the gestation period. The five fetuses were similar in size and weight, with a mean crown-rump-length and body weight of 23.6 cm and 660 grams, respectively. Meconium staining of the skin was evident in all fetuses, and the foetal stomach contents were viscous with clots and yellow in colour. The placentae were white in colour and diffusely thickened.

INVESTIGATIONS

Tiny β -haemolytic colonies were isolated in a heavy predominant growth in a sample of pooled foetal stomach contents (P504054/19/1) from three of the fetuses randomly selected. Gram-positive diphtheroids were seen in a Gram stain of the colonies and characterisation by matrix assisted laser desorption ionisation time-of-flight mass spectrometry, API Coryne and a positive CAMP reaction with *Staphylococcus aureus* as indicator strain identified them as *Trueperella abortusuis*. Molecular characterisation, including sequencing of 16S rRNA gene and 16S-23S rDNA intergenic spacer region further confirmed the identity of the strain as *T. abortusuis* (Figure 1).

This is an open access article under the terms of the [Creative Commons Attribution](https://creativecommons.org/licenses/by/4.0/) License, which permits use, distribution and reproduction in any medium, provided the original work is properly cited.

© 2021 The Authors. *Veterinary Record Case Reports* published by John Wiley & Sons Ltd on behalf of British Veterinary Association

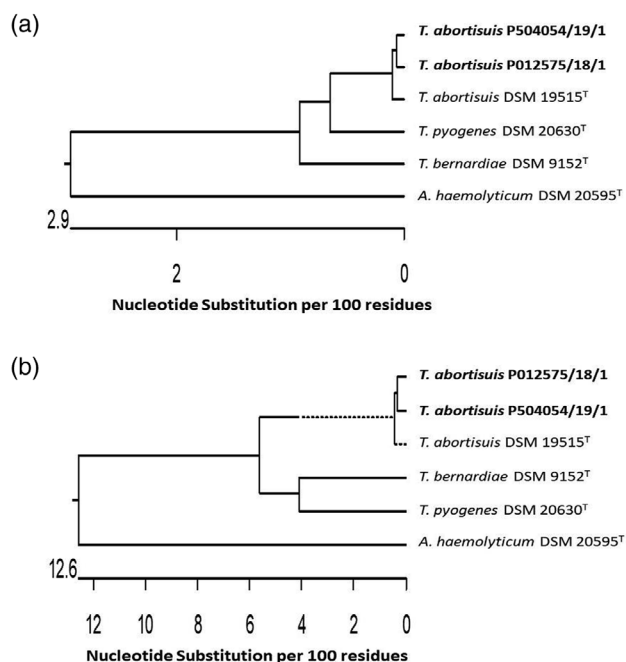

FIGURE 1 Phylogenetic analysis based on nucleotide sequences of 16S rRNA gene (16S) (a) and 16S-23S rDNA intergenic spacer region (ISR) (b) of the investigated *T. abortus* P504054/19/1 isolated from aborted swine fetuses and *T. abortus* P012575/18/1 isolated from prepuce of a boar (unpublished data) compared with the type strains *T. abortus* DSM 19515^T, *T. pyogenes* DSM 20630^T, *T. bernardiae* DSM 9152^T and *A. haemolyticum* DSM 20595^T

Culture of the placenta produced a heavy mixed growth including lactose-fermenting coliforms, an unidentified *Streptococcus* species and *Staphylococcus* species, which would likely have impeded the presence of any smaller and slower-growing colonies of *T. abortus*.

Histopathological examination of lung tissue from all five foetuses showed low-grade to moderate mixed inflammatory cell infiltrates with aggregates of mononuclear cells and neutrophils in bronchioles and alveolar spaces (Figure 2a), and some interstitial mononuclear cell infiltration. Gram-positive bacteria were present in bronchioles and alveolar spaces in association with inflammation (Figure 2b). Some bacteria were clearly diphtheroid in morphology, consistent with the isolation of *T. abortus*. Cellular debris and proteinaceous material were also present in bronchioles.

All four placentas showed acute placentitis. In three of the placentas, there were widespread exudative inflammatory changes associated with bacterial colonisation by numerous gram-positive bacteria (Figures 3, 4a and 4b). The placentae were oedematous with numerous neutrophil infiltrates. Necrosis and inflammation affected the placental villi, and there was inflammatory debris adjacent to the placental fronds. In the fourth placenta, the changes were mild and only present in small foci in the sections examined. Diphtheroids were not observed in the sections of placenta that were processed. The other foetal tissues examined (liver, kidney, heart and brain) were all within normal limits.

PCR testing for Porcine Parvovirus and PRRS was negative.

DIFFERENTIAL DIAGNOSIS

Identification of the other bacteria isolated from placenta and foetal stomach contents was not further pursued at the time

LEARNING POINTS/TAKE HOME MESSAGES

- First report of porcine abortion associated with *Trueperella abortus* in the United Kingdom.
- *Trueperella abortus* appears to have an affinity to the reproductive and urinary tract of swine.
- The organism may cause sporadic abortions in swine.

of investigation, as *T. abortus* was isolated in predominant culture from the latter.

TREATMENT

There was no illness detected in the sow to prompt treatment for abortion.

Outcome and follow-up

The stockperson reported a slight increased rate of return to service (not quantified further), and two cases of abortions occurred on farm following the initial investigation. The aborting sows had both been off feed at the time of abortion, and one was also lame. Laboratory investigation of one of these cases did not find evidence of infectious disease as a cause of abortion.

DISCUSSION

Trueperella abortus was initially described by Azuma et al in 2009, based on isolation of the bacterium from a placenta of a sow following abortion.¹ A further paper based on nine strains collected over a 9-month period from the urogenital tract of pigs with varying clinical signs was published in 2011.² Four strains of *T. abortus* have also been isolated from an umbilical swab, two anal swabs and from a placenta after abortion from pigs in Germany,³ and from a routine microbiological screening of extended boar semen in the United States.⁴ Six different strains of *T. abortus* were further cultured over a 5-month period from porcine abortion material of a single farm in Germany.⁵

In the United Kingdom, *T. abortus* has not been reported; however, the organism has been isolated from the prepuce of a boar (P012575/18/1) kept in Midlothian, Central Scotland on a single occasion by Scotland's Rural College Veterinary Services (unpublished finding). In that case, the 7-month-old teaser boar was submitted for post-mortem examination after showing signs of malaise during transport and subsequently died. Gross and histopathological examination identified subacute systemic infection with *Erysipelothrix rhusiopathiae* as the cause of death. *Trueperella abortus* was isolated in moderate pure growth from a bloody exudate detected in the preputial diverticulum. Trauma to the prepuce was suspected as the boar fell while being unloaded and haematuria was present in the following days. Microscopic examination of the area was not undertaken as systemic erysipelas infection was recorded as the cause of death.

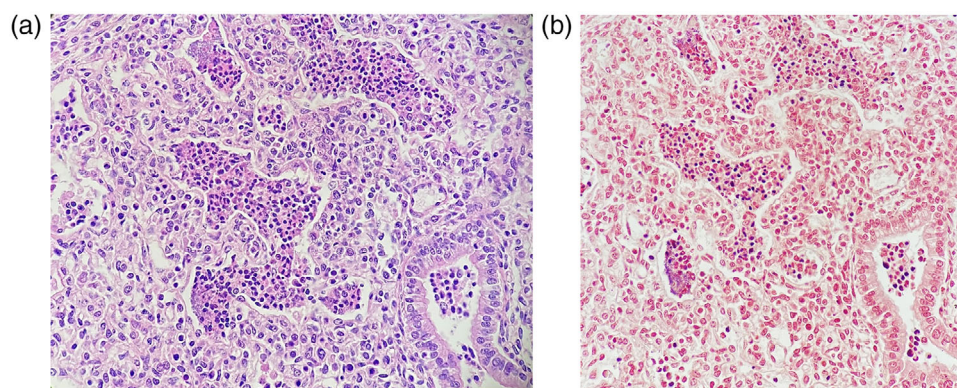

FIGURE 2 Foetal lung (x400) showing mixed inflammatory cell infiltration in a bronchiole and in alveolar spaces associated with bacterial infection. Haematoxylin and eosin staining (a) and gram staining (b)



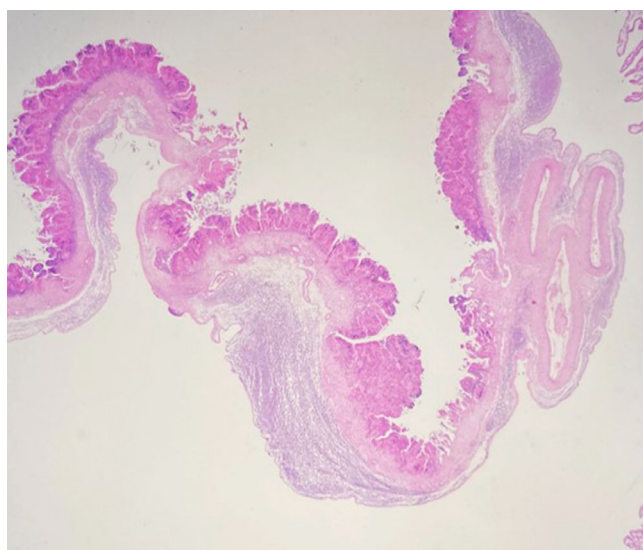

FIGURE 3 Placenta (x40) showing widespread lesions of exudative placentitis. Haematoxylin and eosin staining

In many of the reported cases of *T. abortusuis* infection, the bacterium has been isolated from the reproductive or urinary tracts of pigs, and often in mixed growth with other bacteria,^{2,5} as was also true for this submission. A diagnosis of fetopathy associated with *T. abortusuis* was made in this case, as the bacterium was isolated as the predominant organism within the pooled foetal stomach contents of three foetuses in addition to a histopathological finding of diphtheroid bacteria within inflammatory infiltrates in the bronchi and bronchioles in the piglets. Regrettably, final identification of the *Staphylococcus* and *Streptococcus* species was not undertaken at the time of submission; hence it is not possible to assess the significance of these organisms for the case.

The pathogenesis of infection is unclear, as the aborted dam was not examined or sampled at the time of abortion. Ascending infection, albeit relatively rare in swine, is possible, due to the apparent predilection sites of *T. abortusuis*, evident from the literature. The isolation of the organism from the prepuce of boars further supports a theory of potential passive transfer of the bacterium during natural mating. It was not possible to achieve information about any subsequent potential pregnancies in the sow to monitor whether infection with *T. abortusuis* had resolved or remained latent in the reproductive organs to affect future pregnancies.

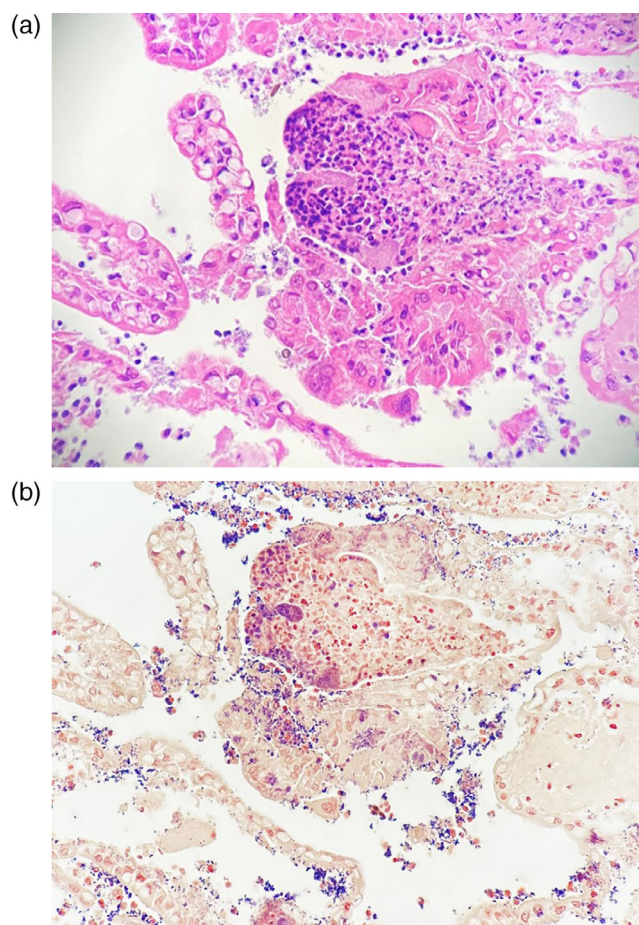

FIGURE 4 Placental frond (x400) showing epithelial degeneration and mixed inflammatory cell infiltration associated with bacterial infection. Haematoxylin and eosin staining (a) and gram staining (b)

Further work is still required to determine the pathogenic importance of *T. abortusuis*; however this case illustrates the organism's involvement in occasional opportunistic abortions in swine. Other similar species within the genera *Trueperella* and *Arcanobacterium* have been reported to cause sporadic abortions in ruminants in the United Kingdom, including *Trueperella pyogenes* in cattle⁷ and *Arcanobacterium pluranimalium* in sheep and cattle.^{8,9}

This case illustrates the importance of a comprehensive sampling protocol in cases of porcine abortion: Aseptic collection of foetal stomach contents for culture in addition to sampling of a range of foetal tissues and placenta fixed in

formalin was invaluable for reaching a diagnosis in this sow. A definitive diagnosis could not have been confidently made with only either bacteriological findings or histopathological examination.

Accession numbers obtained for the *Trueperella abortusuis* sequences in this study have been deposited in Genbank as follows: 16S rRNA genes SUB8645792 = P021575/18/1, SUB8691244 = P504054/19/1; 16S-23S rDNA intergenic spacer region SUB8645888 = P012575/18/1 SUB8691250 = P504054/19/1, respectively.

CONFLICT OF INTEREST

The authors declare that there is no conflict of interest that could be perceived as prejudicing the impartiality of the research reported.

ORCID

Pernille Knos Jørgensen  <https://orcid.org/0000-0001-5967-0998>

REFERENCES

1. Azuma R, Murakami S, Ogawa A, Okada Y, Miyazaki S, Makino T. *Arcanobacterium abortusuis* sp. nov., isolated from a placenta of a sow following an abortion. *Int J Syst Evol Microbiol*. 2009;59:1469–73.
2. Ülbegi-Mohyla H, Hassan AA, Hijazin M, Alber J, Lämmle C, Abdulmawjood A, et al. Characterization of *Arcanobacterium abortusuis* by phenotypic properties and by sequencing the 16S-23S rDNA intergenic spacer region. *Vet Microbiol*. 2011;148:431–3.
3. Metzner M, Erhard M, Samra O, Nagib S, Hijazin M, Alber J, et al. *Trueperella abortusuis*, an emerging pathogen isolated from pigs in Germany. *Berl Münch Tierärztl Wochenschr*. 2013;126:423–26.
4. Bussalieu E, Althouse GC. Identification of *Trueperella abortusuis* contamination in extended boar semen. *J Swine Health Prod*. 2017;25:299–302.
5. Alssahen M, Hassan A, Wickhorst J-P, Samra O, Lämmle C, Glaeser SP, et al. Epidemiological analysis of *Trueperella abortusuis* isolated from cases of pig abortion of a single farm. *Folia Microbiol*. 2020;65:491–6.
6. Wickhorst J, Hassan A, Samra O, Alssahen M, Lämmle C, Prenger-Berninghoff E, et al. First report on the isolation of *Trueperella abortusuis* from companion animals. *Res Vet Sci*. 2019;125:465–7.
7. Noakes DE, Parkinson TJ, England GCW. *Veterinary reproduction and obstetrics*. 9th ed. England: Saunders Elsevier; 2009.
8. Foster G, Hunt B. Distribution of *Arcanobacterium pluranimalium* in animals examined in veterinary laboratories in the United Kingdom. *J Vet Diagn Invest*. 2011;23:962–4.
9. Balbutskaya A, Samra O, Nagib S, Hijazin M, Alber J, Lämmle C, et al. Identification of *Arcanobacterium pluranimalium* by matrix-assisted laser desorption ionization-time of flight mass spectrometry and, as novel target, by sequencing pluranimaliumysin encoding gene *pla*. *Vet Microbiol*. 2014;168:428–31.

How to cite this article: Jørgensen PK, Ahmed MFE, Thomson J, Lämmle C, Bell J, Alssahen M, et al. First porcine abortion associated with *Trueperella abortusuis* in the United Kingdom. *Vet Rec Case Rep*. 2021;e129. <https://doi.org/10.1002/vrc2.129>